

Chronic kidney disease caused by tuberous sclerosis complex: lymphangioliomyomatosis diagnosed in an adult woman

Karolina Woziwodzka¹, Marcin Krzanowski¹, Robert Chrzan²,
Tadeusz Popiela², Marek Kuźniewski¹, Katarzyna Krzanowska¹

¹ Department of Nephrology, Jagiellonian University Medical College, Kraków, Poland

² Department of Radiology, Jagiellonian University Medical College, Kraków, Poland

Tuberous sclerosis complex (TSC) is an autosomal dominant genetic disorder characterized by multiple benign tumors, and rarely malignant neoplasms of the skin, brain, eyes, heart, lung, liver, and kidney. Its incidence is 1 in 5000 to 10 000 live births with a high prevalence of lymphangioliomyomatosis (LAM) in adults.¹ Rarely, it contributes to chronic kidney disease (CKD). Most patients with kidney angiomyolipomas in the Tuberous Sclerosis Registry were asymptomatic (82%).²

A 47-year-old woman after right-sided nephrectomy due to bleeding angiomyolipoma, with CKD stage G3bA2, hypertension, diabetes mellitus type 2, epilepsy was admitted to our department to continue the diagnostic workup and prepare her for renal replacement therapy.

In the past, ultrasonography of the abdomen revealed kidney cysts. Soon after, she underwent

an episode of a life-threatening abdominal bleeding from angiomyolipoma leading to right-sided nephrectomy in 1992. Since the operation, a progression of CKD has been observed. In 2010 and 2012, computed tomography (CT) of the head performed due to epilepsy demonstrated multiple calcified subependymal nodules in the walls of the lateral ventricles, typical for tuberous sclerosis (FIGURE 1A). In subsequent magnetic resonance imaging (MRI), cortical / subcortical tubers were found, also characteristic of TSC.

On admission, she had chronic fatigue, sporadic dyspnea during physical effort, and oliguria. Physical examination showed skin lesions: unguinal fibromas around the toenail (FIGURE 1B), hypomelanotic macules on extremities, shagreen patches around the nose (FIGURE 1C), fibrous plaques on the abdomen. Blood test results showed

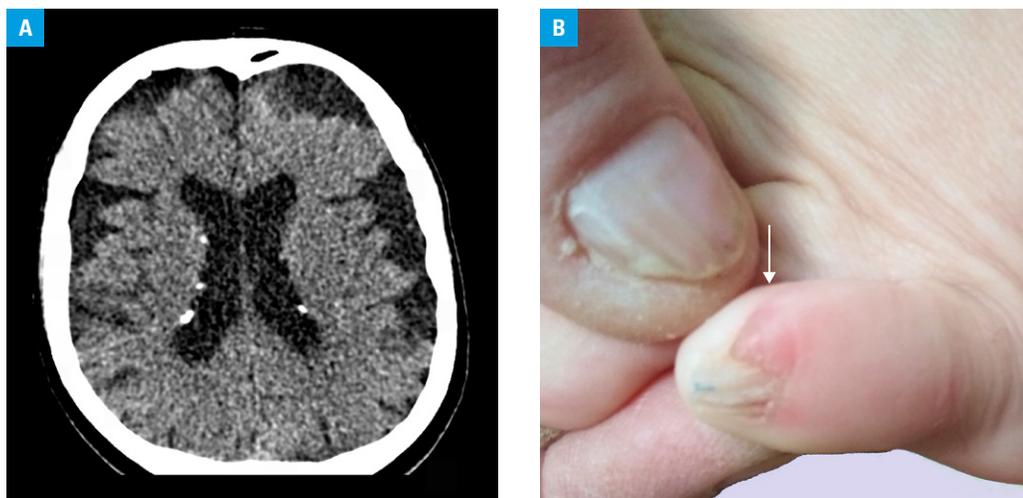

FIGURE 1 Imaging of an adult woman with tuberous sclerosis: **A** – computed tomography of the head showing calcified subependymal nodules; **B** – unguinal fibromas around the toenail (arrow)

Correspondence to:
Katarzyna Krzanowska, MD, PhD,
Department of Nephrology,
Jagiellonian University Collegium
Medicum, ul. Jakubowskiego 2,
30-668 Kraków, Poland,
phone: +48 12 400 28 50,
email: kasiajanda@op.pl
Received: May 22, 2020.
Revision accepted: June 13, 2020.
Published online: July 6, 2020.
Pol Arch Intern Med. 2020;
130 (10): 895-897
doi:10.20452/pamw.15486
Copyright by the Author(s), 2020

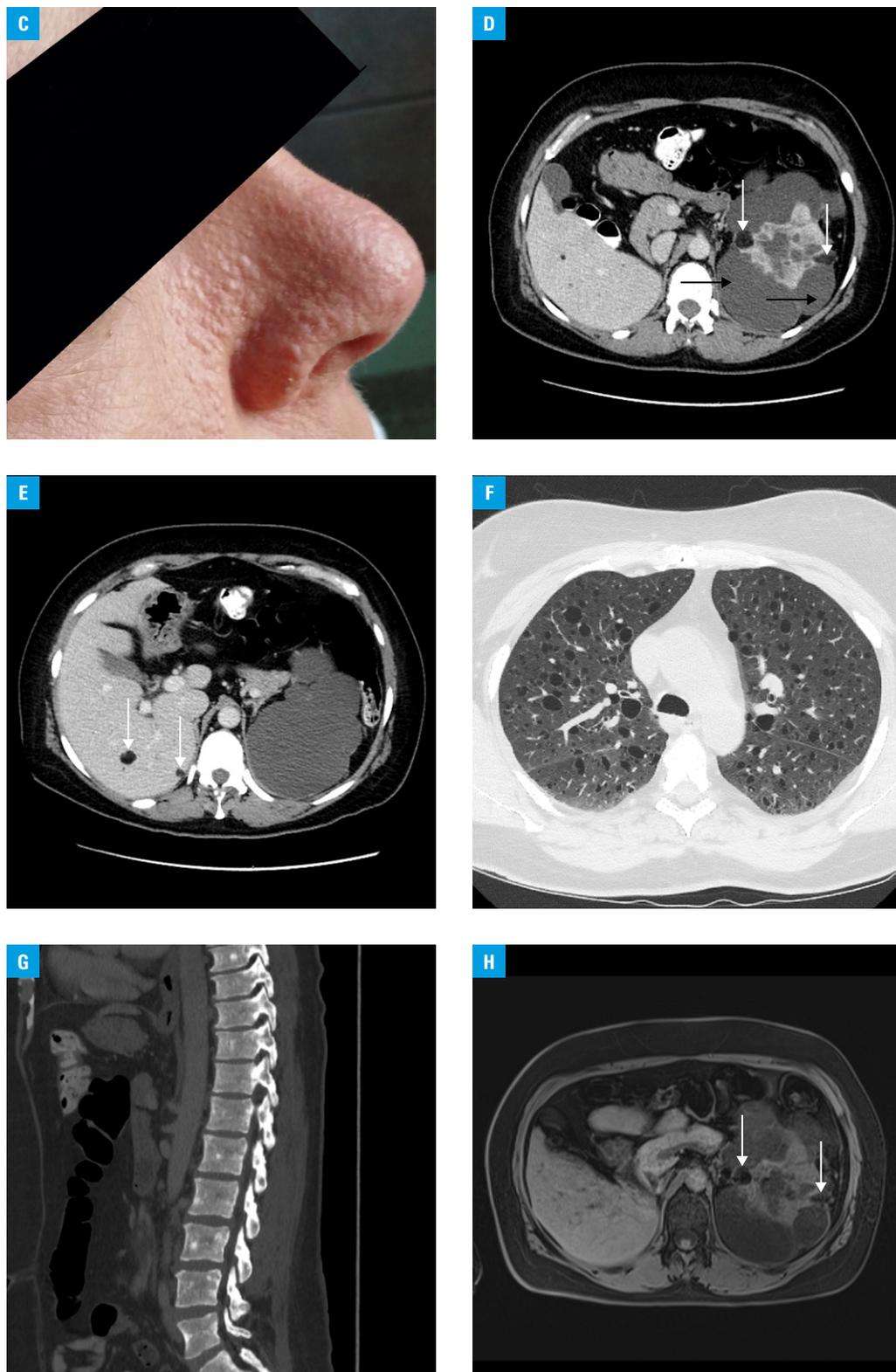

FIGURE 1 Imaging of an adult woman with tuberous sclerosis: **C** – shagreen patches around the nose; **D** – computed tomography of the abdomen, venous phase, showing the left kidney with numerous peripheral cysts (black arrows) and a few angiomyolipomas (white arrows); **E** – computed tomography of the abdomen, venous phase, showing liver angiomyolipomas (arrows); **F** – computed tomography of the chest showing lymphangioleiomyomatosis; **G** – computed tomography showing osteosclerotic foci in the spine; **H** – magnetic resonance of the abdomen, fat saturation sequence, showing angiomyolipomas of the kidney (arrows). The authors obtained informed consent from the patient.

a high level of creatinine of 311 $\mu\text{mol/l}$ (reference range, 44–80 $\mu\text{mol/l}$), estimated glomerular filtration rate of 15 ml/min/1.73 m² (reference range >60 ml/min/1.73 m²), urea nitrogen level of

19.9 mmol/l (reference range, 2.76–8.07 mmol/l), and parathormone level of 604 pg/ml (reference range, 14.9–56.9 pg/ml). Abdomen CT revealed the left kidney measuring 270 × 142 × 143 mm

with numerous peripheral cysts and a few lesions with fat attenuation, typical for kidney angiomyolipomas as well as a few liver angiomyolipomas (FIGURE 1D and 1E).

Chest CT revealed pulmonary tissue pattern characteristic of LAM (FIGURE 1F). It also confirmed numerous small osteosclerotic foci in the spine that may occur in TSC (FIGURE 1G).

Angiomyolipomas, even fat-poor with no macroscopic foci of fat, may be well visualized on MRI.³ A month later, during the second hospitalization in our department, MRI of the abdomen confirmed angiomyolipomas of the kidney and liver (FIGURE 1H).

The whole clinical presentation led to the diagnosis of TSC with LAM. The patient had pulmonary consultation and received permanent ambulatory care due to dyspnea and LAM. After consultations and screening tests in CKD stage 4/5, she was registered on the national waiting list for a kidney transplantation.

Usually, TSC is diagnosed in childhood or in young adults. Most commonly, the disease affects the brain (90%) and the kidneys, with angiomyolipomas occurring in 80% and renal cystic disease in 50% of patients. Pulmonary involvement, especially LAM, is the third most common symptom of TSC, affecting 35% of female patients with TSC.¹ Skeletal osteosclerotic foci in tuberous sclerosis were also described in the literature.⁴ Moreover, approximately 40% of patients with TSC experience a premature decline in glomerular filtration rate in the absence of angiomyolipoma bleeding or interventions.⁵

Our patient, despite the presence of skin, head, kidney, and pulmonary lesions typical for the genetic disease, had the final diagnosis at the age of 47.

ARTICLE INFORMATION

ACKNOWLEDGMENTS In cooperation with Tadeusz Popiela, the head of Radiology Department, Jagiellonian University Medical College, Kraków, Poland.

CONFLICT OF INTEREST None declared.

OPEN ACCESS This is an Open Access article distributed under the terms of the Creative Commons AttributionNonCommercialShareAlike 4.0 International License (CC BY-NC-SA 4.0), allowing third parties to copy and redistribute the material in any medium or format and to remix, transform, and build upon the material, provided the original work is properly cited, distributed under the same license, and used for noncommercial purposes only. For commercial use, please contact the journal office at pamw@mp.pl.

HOW TO CITE Woźniowska K, Krzanowski M, Chrzan R, et al. Chronic kidney disease caused by tuberous sclerosis complex: lymphangioliomyomatosis diagnosed in an adult woman. *Pol Arch Intern Med.* 2020; 130: 895-897. doi:10.20452/pamw.15486

REFERENCES

- 1 Lam HC, Siroku BJ, Henske EP. Renal disease in tuberous sclerosis complex: pathogenesis and therapy. *Nat Rev Nephrol.* 2018; 14: 704-716. [↗](#)
- 2 Kingswood JC, Belousova E, Benedik MP, et al. Renal angiomyolipoma in patients with tuberous sclerosis complex: findings from the Tuberous Sclerosis registry to increase disease Awareness. *Nephrol Dial Transplant.* 2019; 34: 502-508. [↗](#)
- 3 Hafron J, Fogarty JD, Hoenig DM, et al. Imaging characteristics of minimal fat renal angiomyolipoma with histologic correlations. *Urology.* 2005; 66: 1155-1159. [↗](#)
- 4 Chrzan R, Urbanik A, Wyrobek-Renczyńska M. Skeletal changes of the spinal column in tuberous sclerosis (Bourneville's disease) – case report. *Pol J Radiol.* 2004; 69: 112-114.
- 5 Bissler JJ, Kingswood JC. Optimal treatment of tuberous sclerosis complex associated renal angiomyolipomata: a systematic review. *Ther Adv Urol.* 2016; 8: 279-290. [↗](#)