CLINICAL IMAGE

Autosomal recessive transmission of familial nonsyndromic dilated cardiomyopathy due to compound desmoplakin gene mutations

Rafał Surmacz¹, Maria Franaszczyk², Małgorzata Pyda³, Rafał Płoski², Zofia T. Bilińska⁴, Waldemar Bobkowski¹

- 1 Department of Pediatric Cardiology, Poznan University of Medical Science, Poznań, Poland
- 2 Department of Medical Biology, Institute of Cardiology, Warszawa, Poland
- 3 Department of Cardiology, Poznan University of Medical Science, Poznań, Poland
- 4 Unit for Screening Studies in Inherited Cardiovascular Diseases, Institute of Cardiology, Warsaw, Poland

Familial nonsyndromic dilated cardiomyopathy (DCM) has a heterogeneous genetic background and is most often transmitted in an autosomal dominant way. Sudden cardiac arrest may be the first manifestation of the disease. Mutations identified in the desmoplakin (*DSP*) gene are a recognized cause of arrhythmogenic right ventricular cardiomyopathy, DCM, and keratodermas. 3

We present a case of a 16-year-old male patient after aborted sudden cardiac arrest due to ventricular fibrillation, which occurred during a football match at school. Resting 12-lead electrocardiography (ECG) performed after clinical stabilization showed sinus rhythm with prolongation of the QT interval (QT, 550 ms; corrected QT [QTc],

470 ms), not sufficient to diagnose long QT syndrome. Echocardiography revealed left ventricular dilation (left ventricular end-diastolic diameter [LVEDD], 6.4 cm), with moderately impaired global systolic function (left ventricular ejection fraction [LVEF], 44%). During 24-hour ECG monitoring, approximately 1000 ventricular extrasystoles of different morphologies were observed. Laboratory tests were positive for tetrahydrocannabinol use. The family history was negative for sudden cardiac death. Cardiac magnetic resonance imaging confirmed DCM with diffused areas of late gadolinium enhancement (FIGURE 1A). Treatment with propranolol and enalapril was started, and an implantable cardioverter-defibrillator was implanted as secondary prevention. The family

Correspondence to: Prof. Waldemar Bobkowski, MD, PhD, Department of Pediatric Cardiology, Poznan University of Medical Science. ul. Szpitalna 27/33, 60-572 Poznań, Poland, phone: +48 61 849 14 48, email: wbobk@mp.pl (for clinical Prof. Rafal Płoski, MD, PhD, Department of Medical Biology, Institute of Cardiology, ul. Alpejska 42, 04-628 Warszawa, Poland, phone: +48 22 343 44 27, email: rploski@wp.pl (genetic issues) Received: September 20, 2018. Revision accepted: October 12, 2018. Published online: November 6, 2018 Conflict of interest: none declared. Pol Arch Intern Med. 2018; 128 (12): 785-787 doi:10.20452/pamw.4365 Copyright by Medycyna Praktyczna,

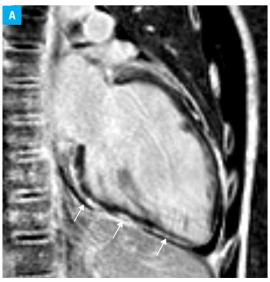

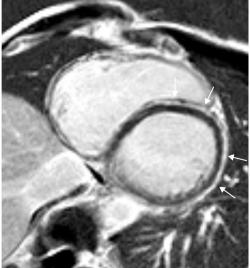

FIGURE 1 A - cardiac magnetic resonance: diffuse foci of late gadolinium enhancement in the proband (arrows)

FIGURE 1 B – cardiac magnetic resonance: diffuse foci of late gadolinium enhancement in the proband's twin brother (arrows); C – the pediaree of the family with double desmoplakin mutation; D - integrative Genomics Viewer and Sanger sequencing views of both desmoplakin variants in the proband, proband's twin brother, and their father

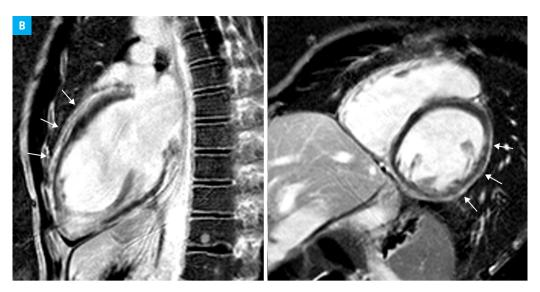

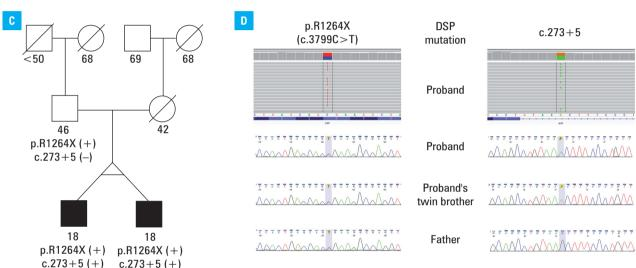

history was negative for heart disease; the patient's mother died of extracardiac disease.

An asymptomatic twin brother of the patient was subsequently screened. Echocardiography confirmed DCM (LVEDD, 6.0 cm), with moderately impaired LVEF (41%). On 12-lead ECG, a borderline prolonged QT interval was observed (QTc, 450–480 ms). A few ventricular extrasystoles and about 1000 supraventricular extrasystoles were recorded on 24-hour ECG monitoring. Cardiac magnetic resonance imaging also showed signs of DCM with diffused areas of late gadolinium enhancement (FIGURE 1B). Treatment with metoprolol and ramipril was started.

Cardiovascular screening of a 46-year-old asymptomatic father revealed sinus rhythm with a borderline prolonged PR interval (207 ms) and nonspecific intraventricular conduction delay (QRS, 116 ms) on ECG. Echocardiography revealed normal left ventricular size (5.3 cm) and function (LVEF, 72%).

No evidence of right ventricular involvement was found in any of the patients. Genetic counseling and testing were performed in the proband, with subsequent testing in the proband's brother and father. Next-generation sequencing (TruSight Cardio Sequencing Panel, Illumina; mean coverage, 269.7x; ge20, 98.7%) identified the heterozygous nonsense variant p.R1267X/c.3799C>T (rs121912997) and the heterozygous splice region variant c.273+5G>A (rs200473206) in the *DSP* gene (NM_004415) (FIGURE 1C). Genetic testing of the brother and father revealed the p.R1267X mutation in both patients and c.273+5G>A only in the brother, thus confirming autosomal recessive transmission. The analysis did not reveal any genetic cause of the borderline prolonged QT interval in the brother.

The homozygous nonsense variant R1267X was previously reported in a 4-year-old child with arrhythmogenic DCM, with left and right ventricular involvement, epidermolytic palmoplantar keratoderma, and wooly hair, while the splice variant was reported in patients with arrhythmogenic right ventricular cardiomyopathy. No skin abnormalities were found in our family.

In conclusion, compound heterozygotic *DSP* variants cause early-onset nonsyndromic DCM, while the truncating variant R1267X alone is weakly penetrant.

ACKNOWLEDGMENTS ZTB and MF are supported by a DETECTIN-HF grant from the European Research Area Network on Cardiovascular Diseases (ERA-CVD).

OPEN ACCESS This is an Open Access article distributed under the terms of the Creative Commons AttributionNonCommercialShareAlike 4.0 International License (CC BY-NC-SA 4.0), allowing third parties to copy and redistribute the material in any medium or format and to remix, transform, and build upon the material, provided the original work is properly cited, distributed under the same license, and used for noncommercial purposes only. For commercial use, please contact the journal office at pamw@mp.pl.

REFERENCES

- 1 Towbin JA, Lowe AM, Colan SD, et al. Incidence, causes, and outcomes of dilated cardiomyopathy in children. JAMA. 2006; 296: 1867-1876.
- 3 Bauce B, Rampazzo A, Basso C, et al. Clinical phenotype and diagnosis of arrhythmogenic right ventricular cardiomyopathy in pediatric patients carrying desmosomal gene mutations. Heart Rhythm. 2011; 8: 1686-1695.
- 4 Uzumcu A, Norgett EE, Dindar A, et al. Loss of desmoplakin isoform I causes early onset cardiomyopathy and heart failure in a Naxos-like syndrome. J Med Genet. 2006; 43: e05.
- 5 Basso C, Czarnowska E, Della Barbera M, et al. Ultrastructural evidence of intercalated disc remodelling in arrhythmogenic right ventricular cardiomyopathy: an electron microscopy investigation on endomyocardial biopsies. Eur Heart J. 2006; 27: 1847-1854.