

Supplementary material

Sławek-Szmyt S, Araszkiwicz A, Jankiewicz S, et al. Intracranial hemorrhage in a patient with pulmonary embolism: how to overcome 2 problems? Pol Arch Intern Med. 2023; 133: 16422. doi:10.20452/pamw.16422

Please note that the journal is not responsible for the scientific accuracy or functionality of any supplementary material submitted by the authors. Any queries (except missing content) should be directed to the corresponding author of the article.

Supplementary Figure S1 Pulmonary angiography of the right and left pulmonary arteries before the procedure showing a massive bilateral clot burden with the occlusion of the right interlobar artery.



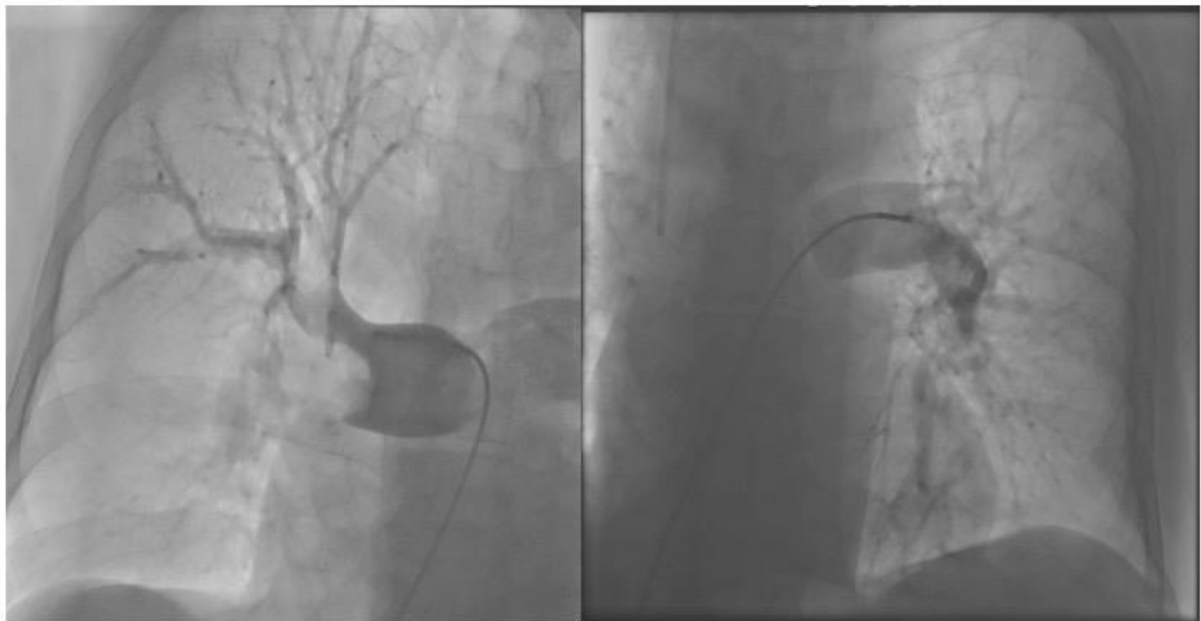

Supplementary Figure S2 Control pulmonary angiography of right and left pulmonary arteries showing a bilateral

